Superior View of Left Shoulder



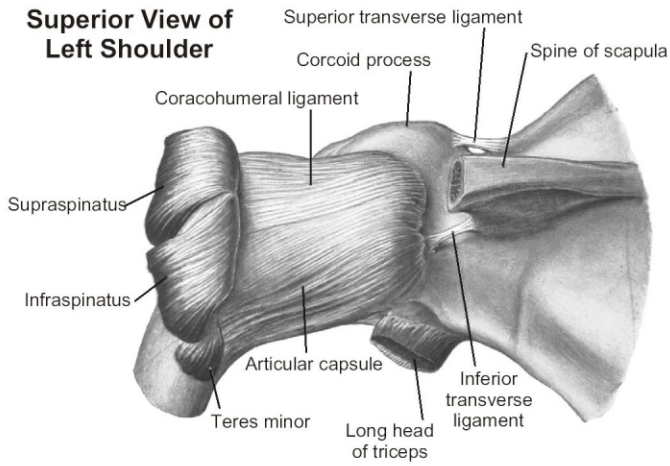

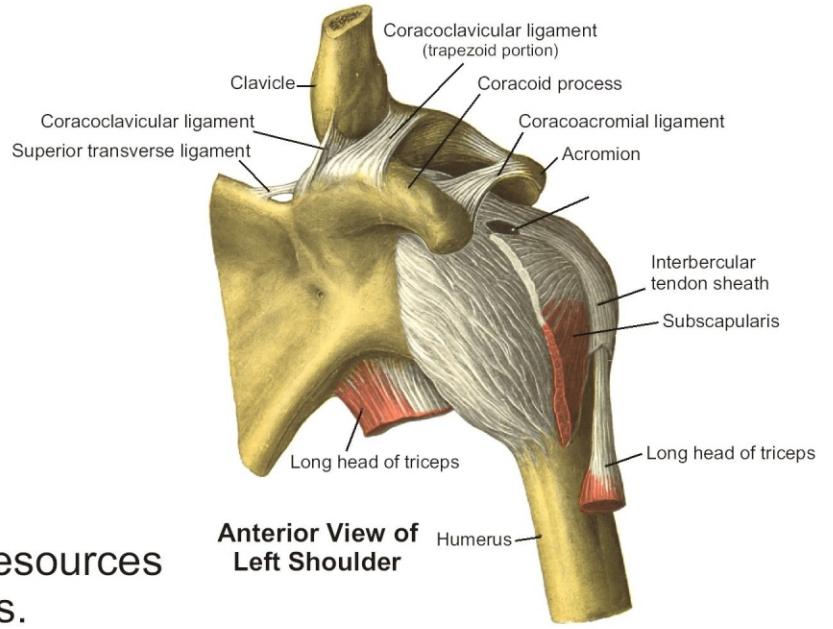

Anterior View of Left Shoulder

Copyright 2010 www.AnatomicalPrints.com
 www.DCFfirst.com Chiropractic Resources
 for Doctors, Students and Patients.

Posterior View of Left Shoulder



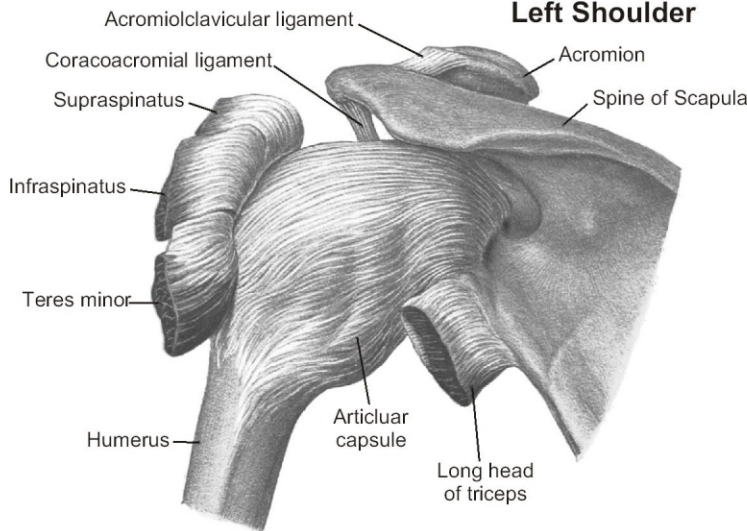

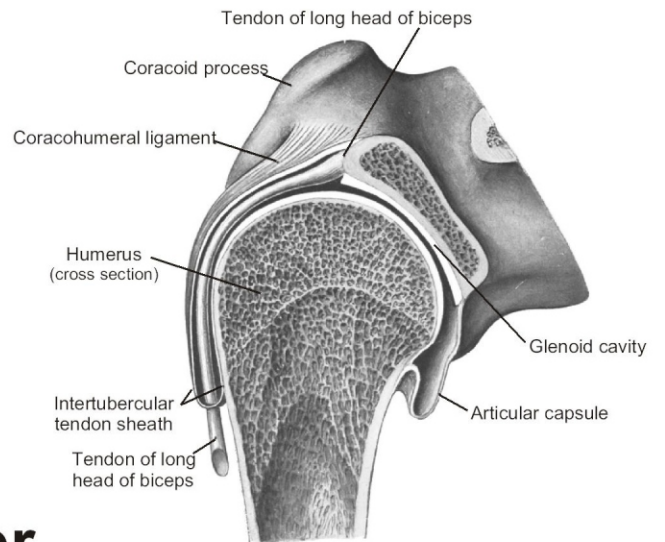

Longitudinal Section of Shoulder Joint

Ligaments of the Shoulder

Lateral View of Left Shoulder Joint



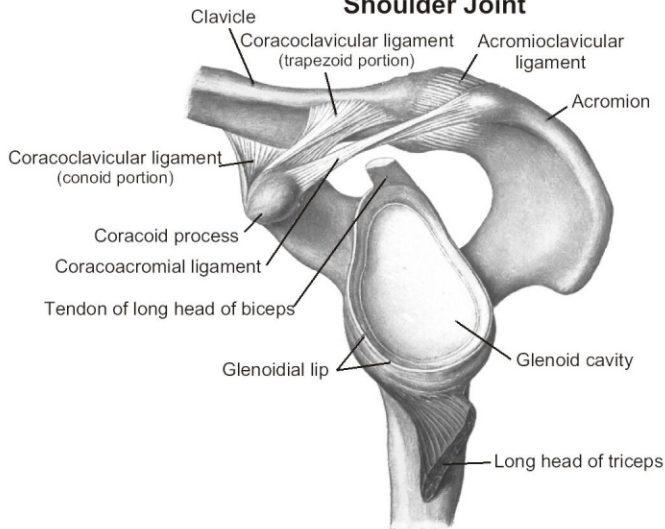

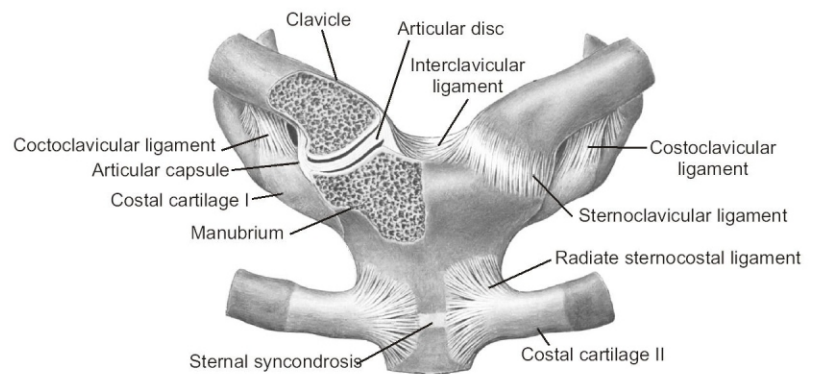

Anterior View of Sternoclavicular Joints