# Spinal Anatomy

Copyright 2010 www.DCFirst.com  
& www.ChiropracticPoster.com



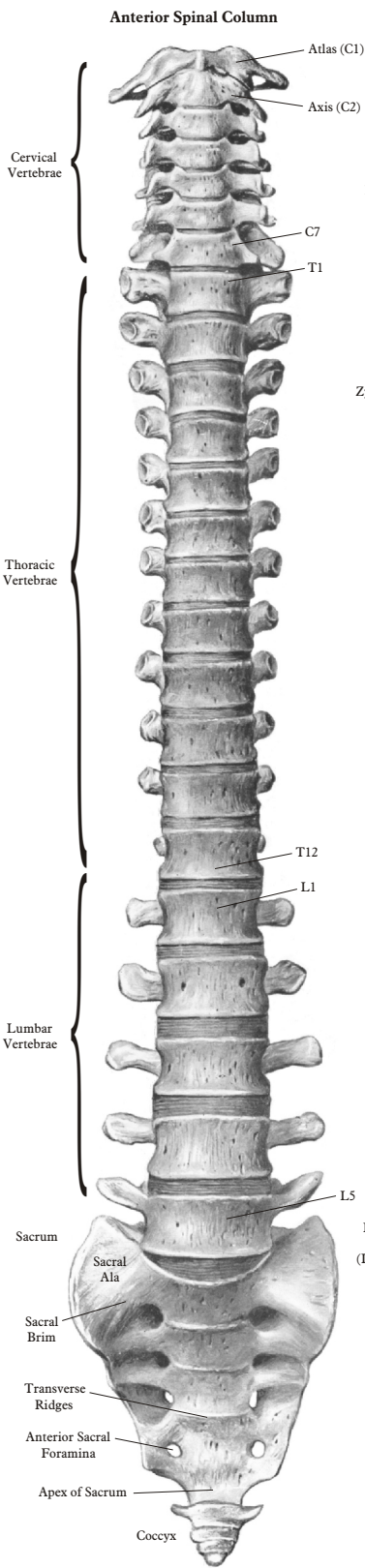

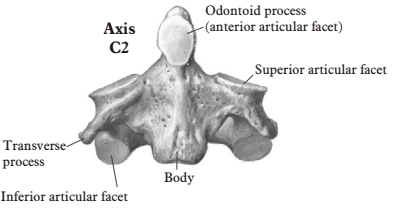

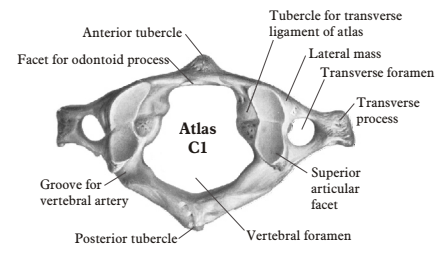

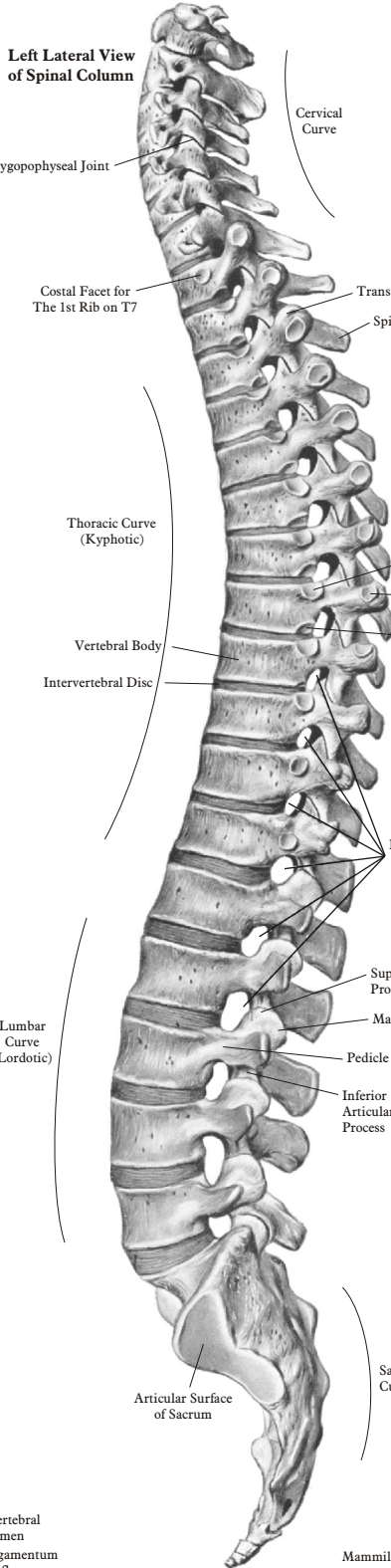

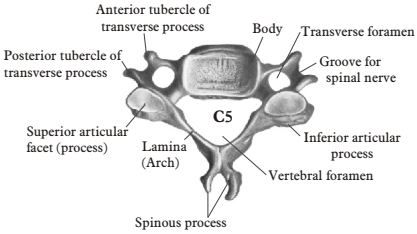

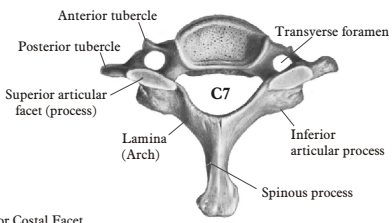

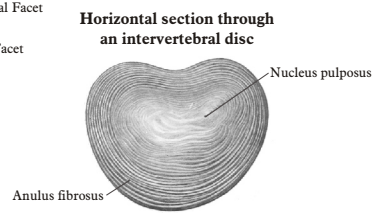

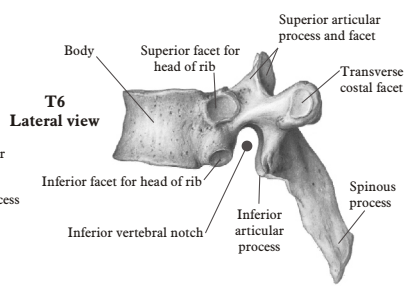

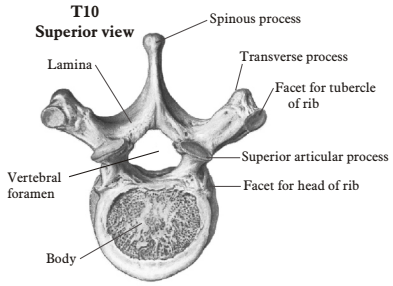

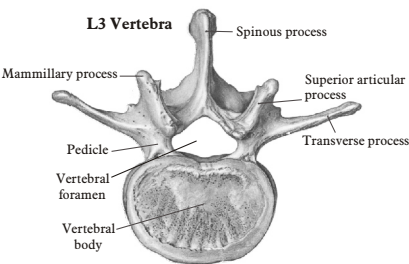

**Posterior Spinal Column**



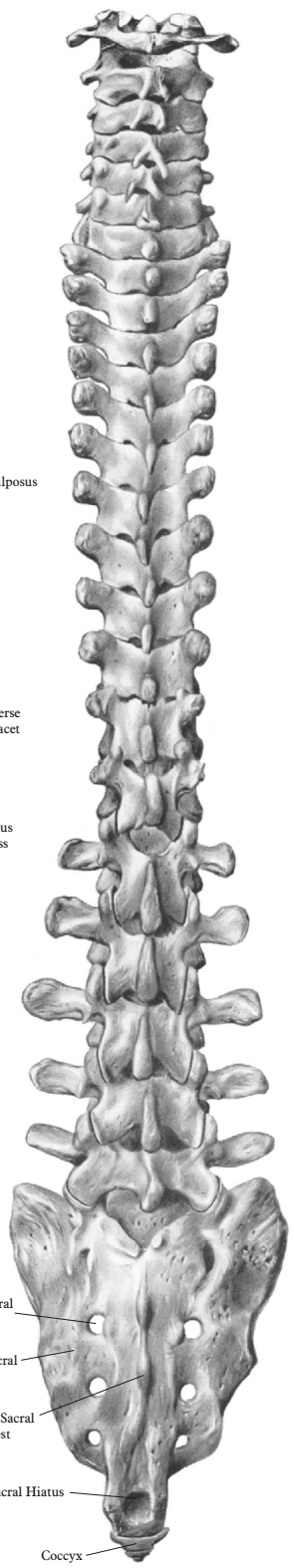

**Ligamenta flava connecting two thoracic vertebrae.**

